



PATIENT

Lux Johri

SPECIES

Canine

BREED

CKCS

SEX

MN

AGE

2013

WEIGHT

26.8lbs

PRESENTING CLINICAL SIGNS

History: History of MR, 5/6 murmur. Medications: Enalapril, Pimobendan, Lasix

ELECTROCARDIOGRAPHIC FINDINGS *Note: Single lead ECGs are evaluated as a rhythm strip. Morphology/MEA cannot be definitively commented on.

A single lead ECG is available from an AliveCor monitor; 50mm/s, 20mm/mV. Baseline interference. The average heart rate is 140bpm (range 136-150bpm). The rhythm is sinus in origin, with a p for every QRS complex and vice versa. The P and QRS morphologies are positive with normal dimension. No ectopic beats, pauses or dysrhythmias observed. ECG diagnosis: Normal sinus rhythm.

INTERPRETATION OF THE FINDINGS & FURTHER RECOMMENDATIONS

Normal sinus rhythm. No dysrhythmias observed.

IMAGES



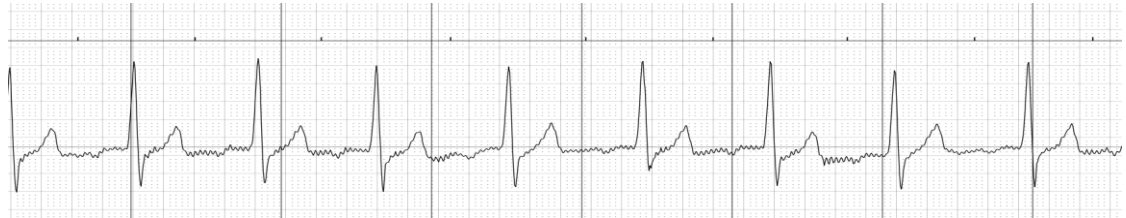

INTERPRETED BY

Maggie Machen Lamy, DVM, DACVIM (Cardiology)

IMAGING PERFORMED BY

Rebekah Jakum, CVT ARDMS/RVT

The information and recommendations provided are based on the images presented by the referring veterinarian. No evaluation can be communicated regarding pathology that was not visible in the image/video clips provided.

Thank you for this referral. If the clinical or image interpretation does not parallel your findings or if I can be of any further assistance please contact me.

Maggie Machen Lamy, DVM

Diplomate of the American College of Veterinary Internal Medicine (Cardiology)
info@sonopath.com

HOSPITAL NAME

New Britain VC

REFERRING VET

Dr. Bandekar

INVOICE

29230

DATE

2/23/23